



# Pathologie de la Cheville & l'Arrière-Pied

Matthieu Begin

EPU – 12 octobre 2017

---

# Plan

- ☑ Cheville
  - Lésion du dôme talien
  - Prothèse - arthrodeèse
- ☑ Pathologie d'Achille
  - Rupture
  - Tendinopathie
- ☑ Luxation des tendons fibulaires
- ☑ Synostoses

# Dôme talien

- F 15 ans, chute d'un gradin
- Rx - TDM

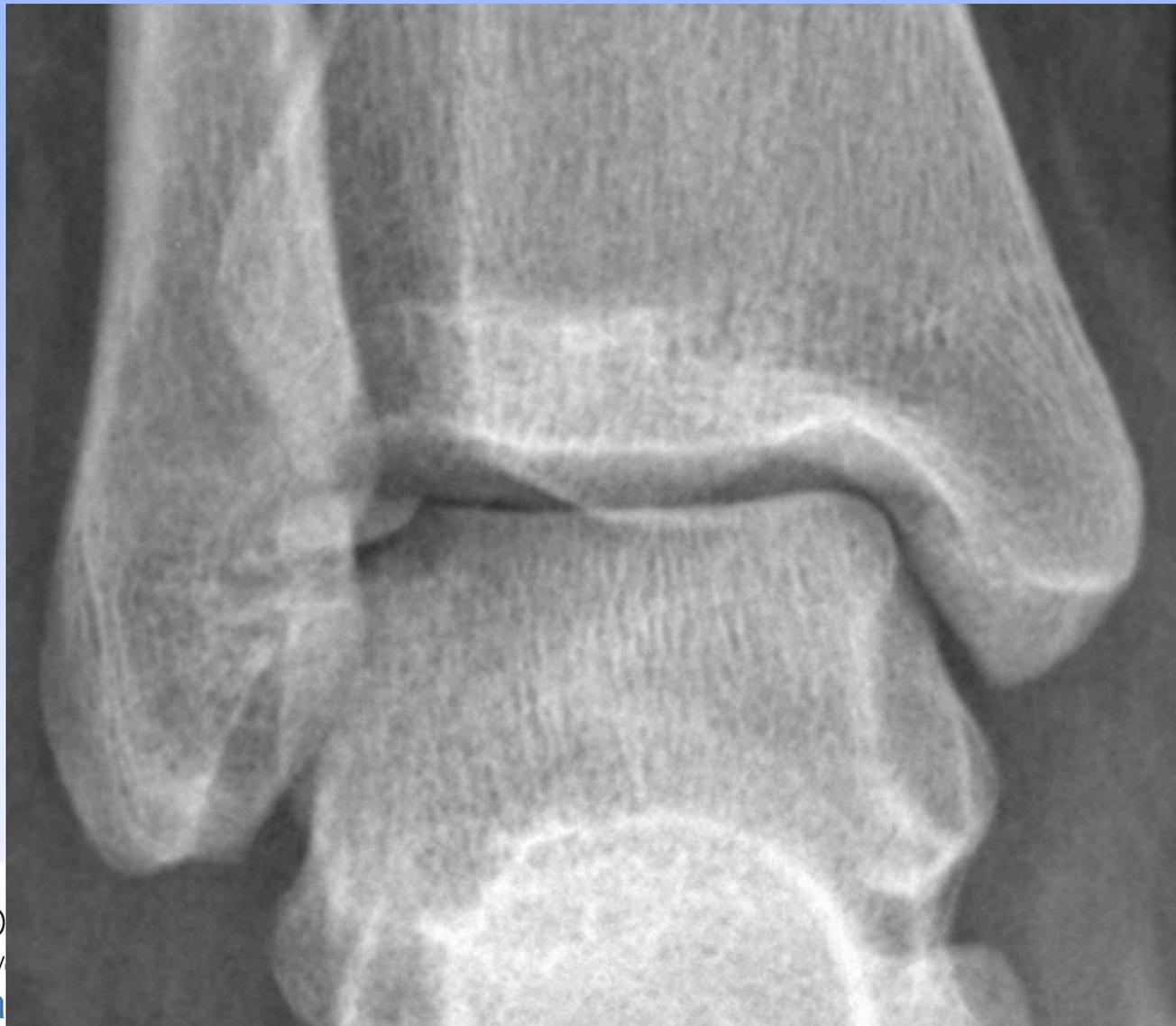

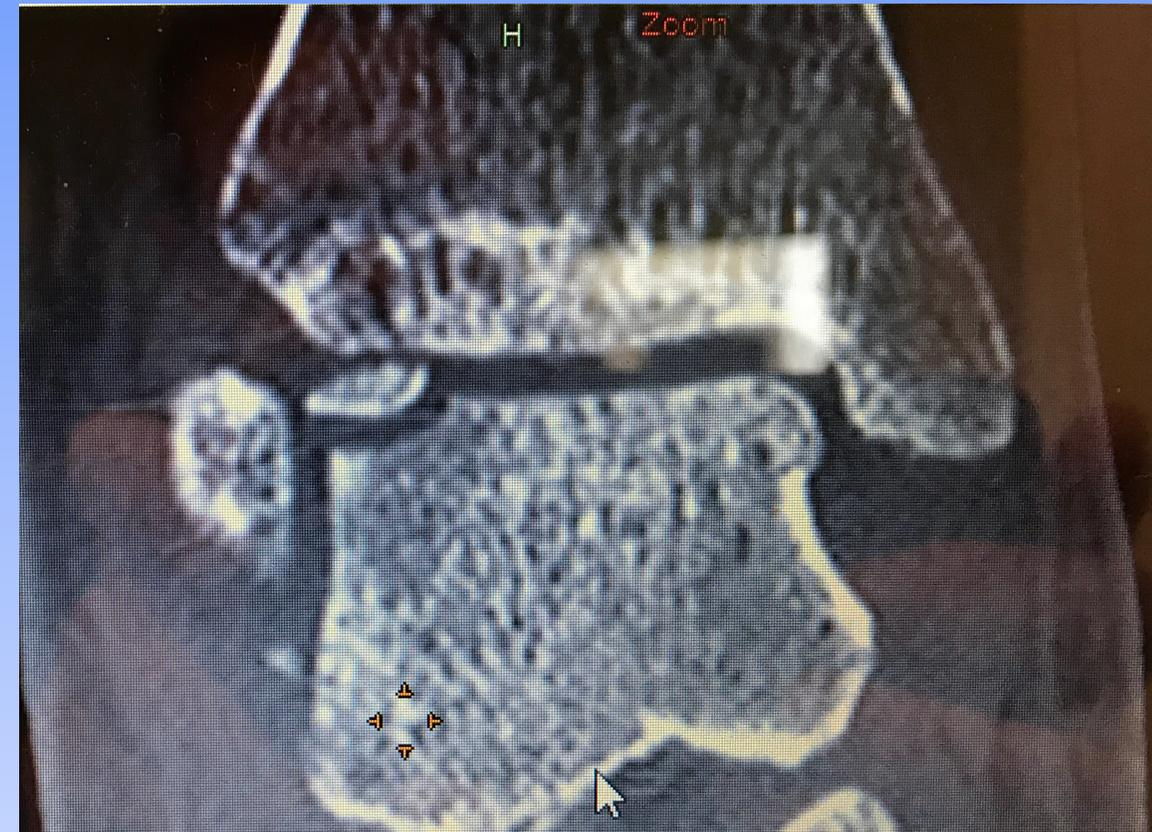

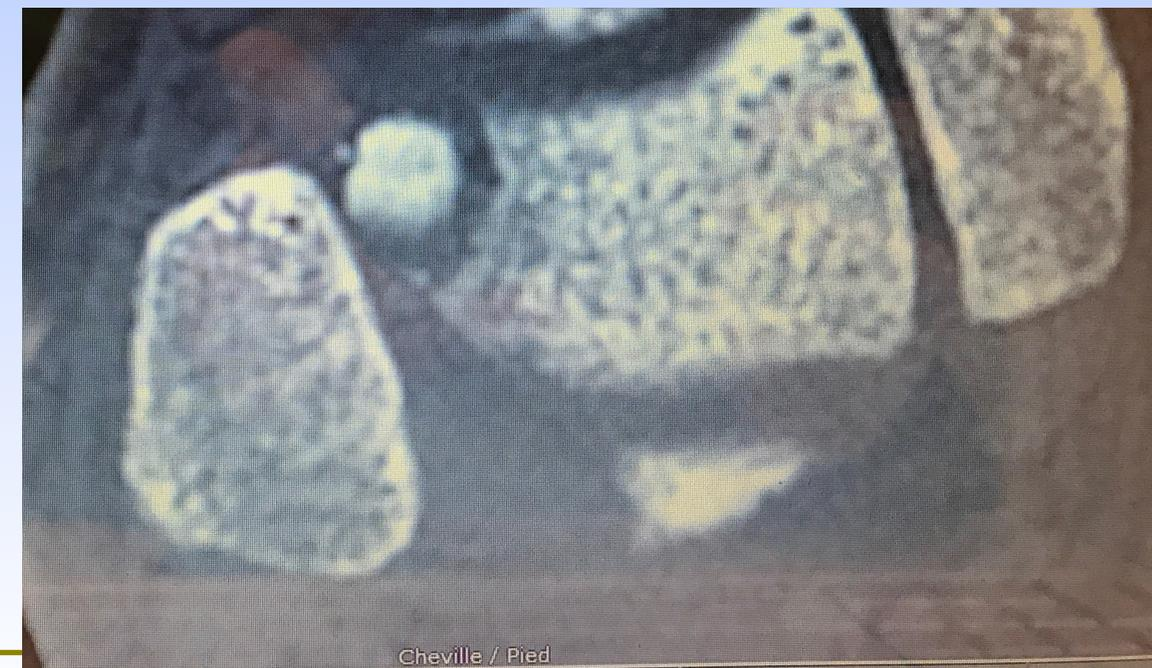

# Fragment Ostéo-cartilagineux



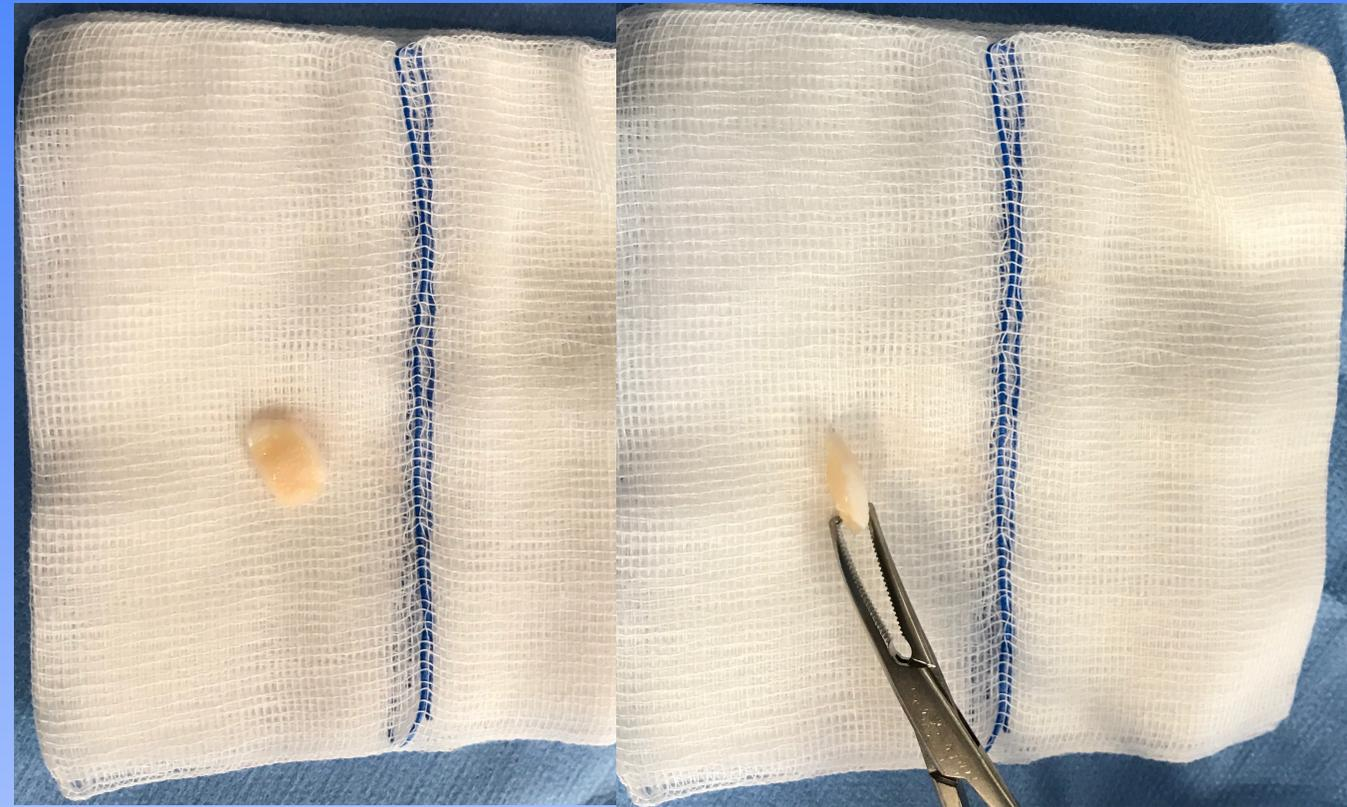

Tentative de fixation...

-> perforations





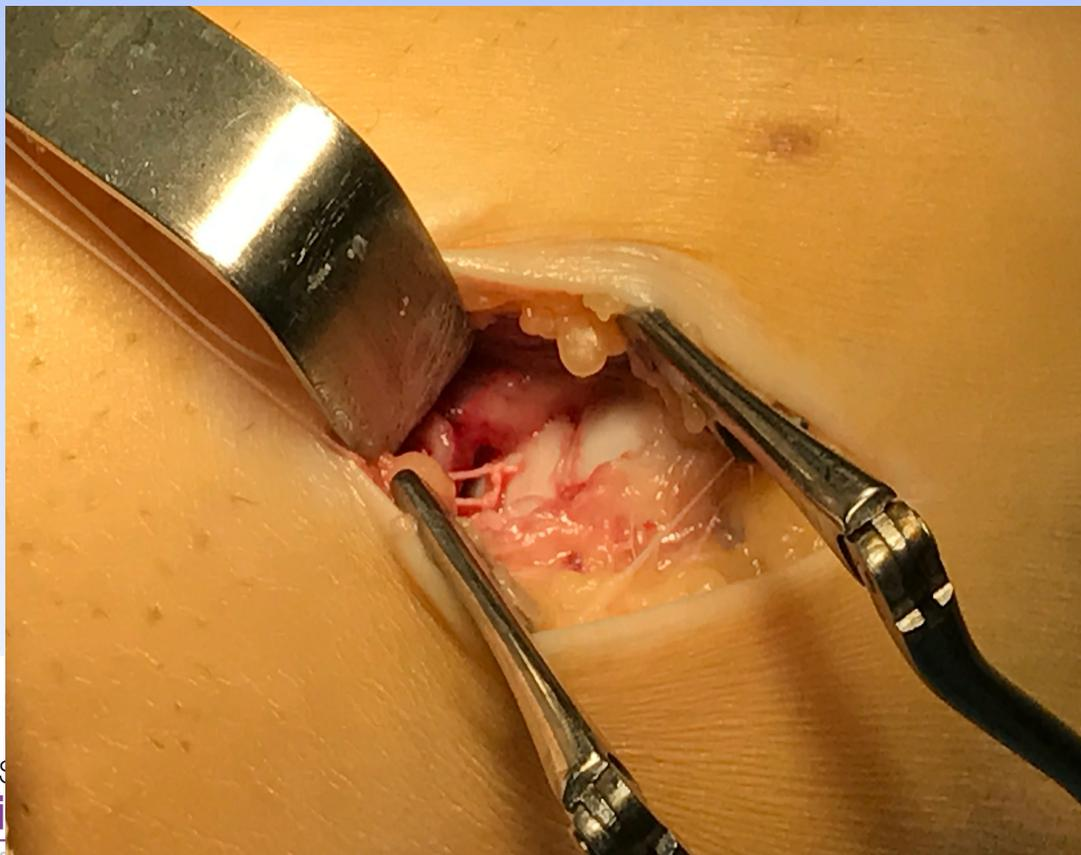

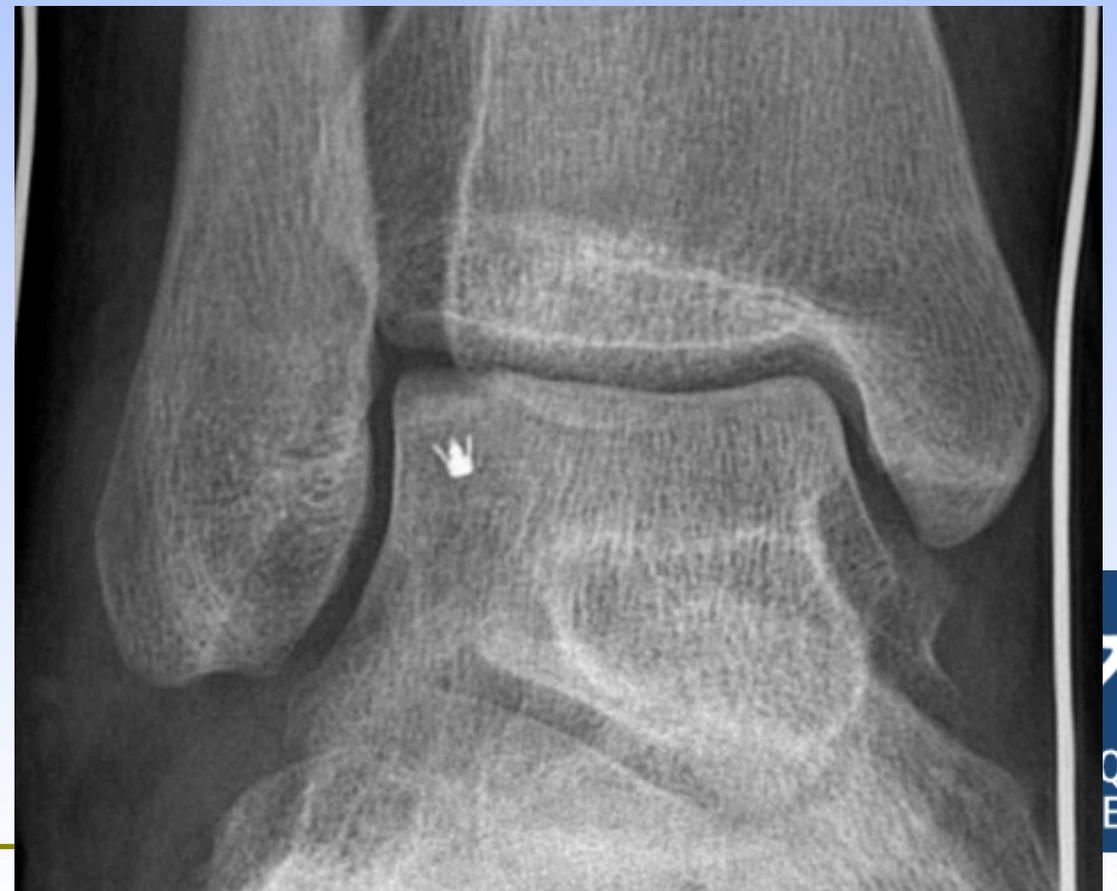

# Arthrose tibio-talienne

**Usure**



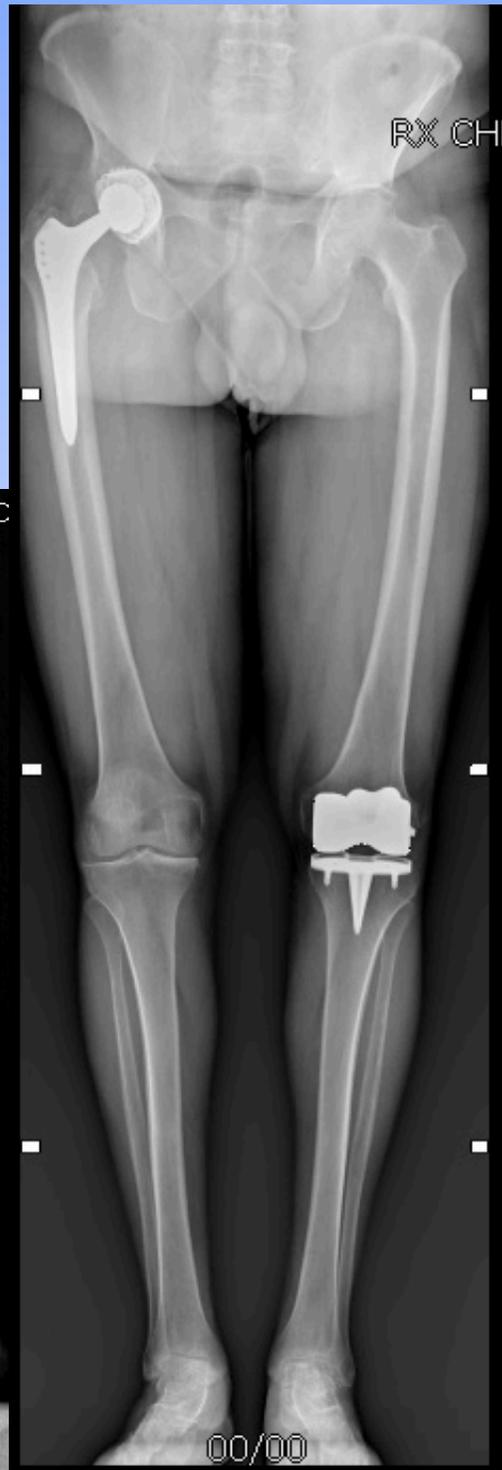

**vs**

**Post-trauma**



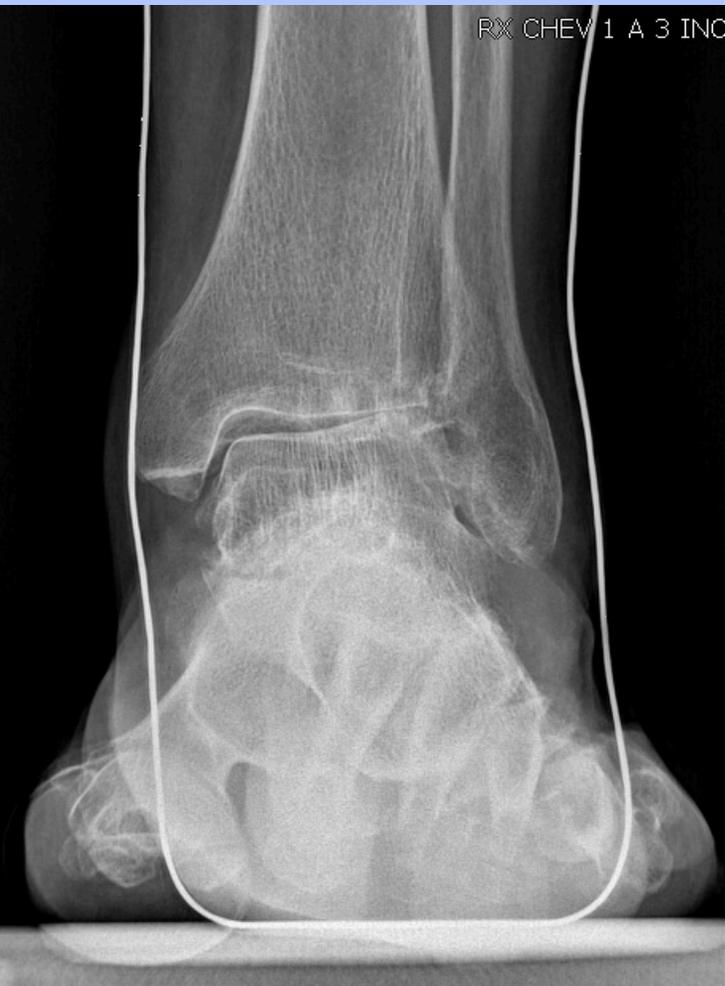

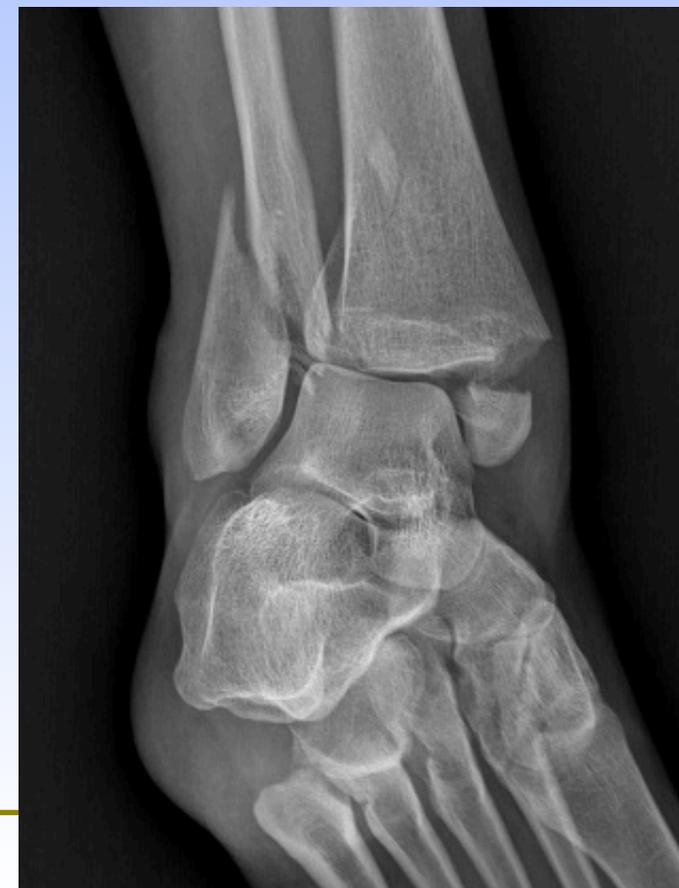

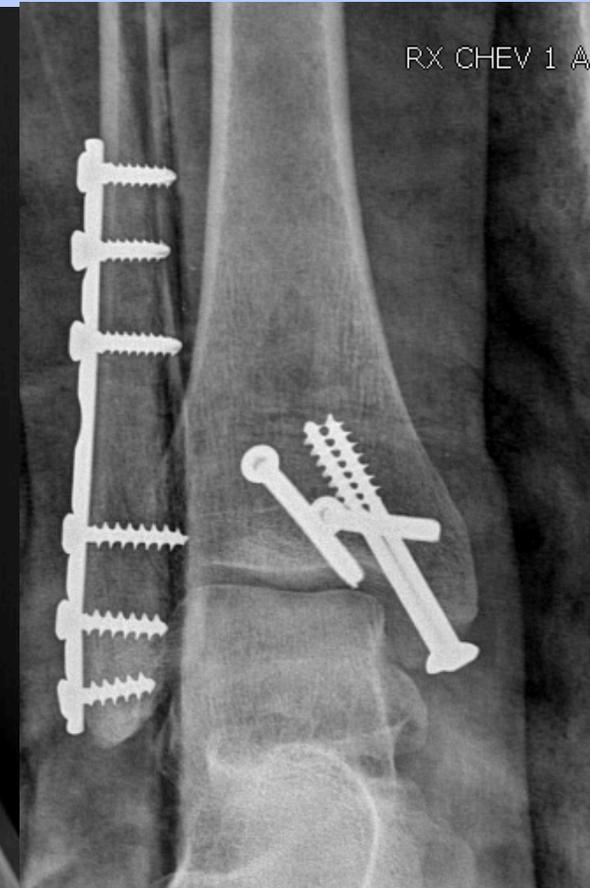

# Prothèse vs Arthrorodèse

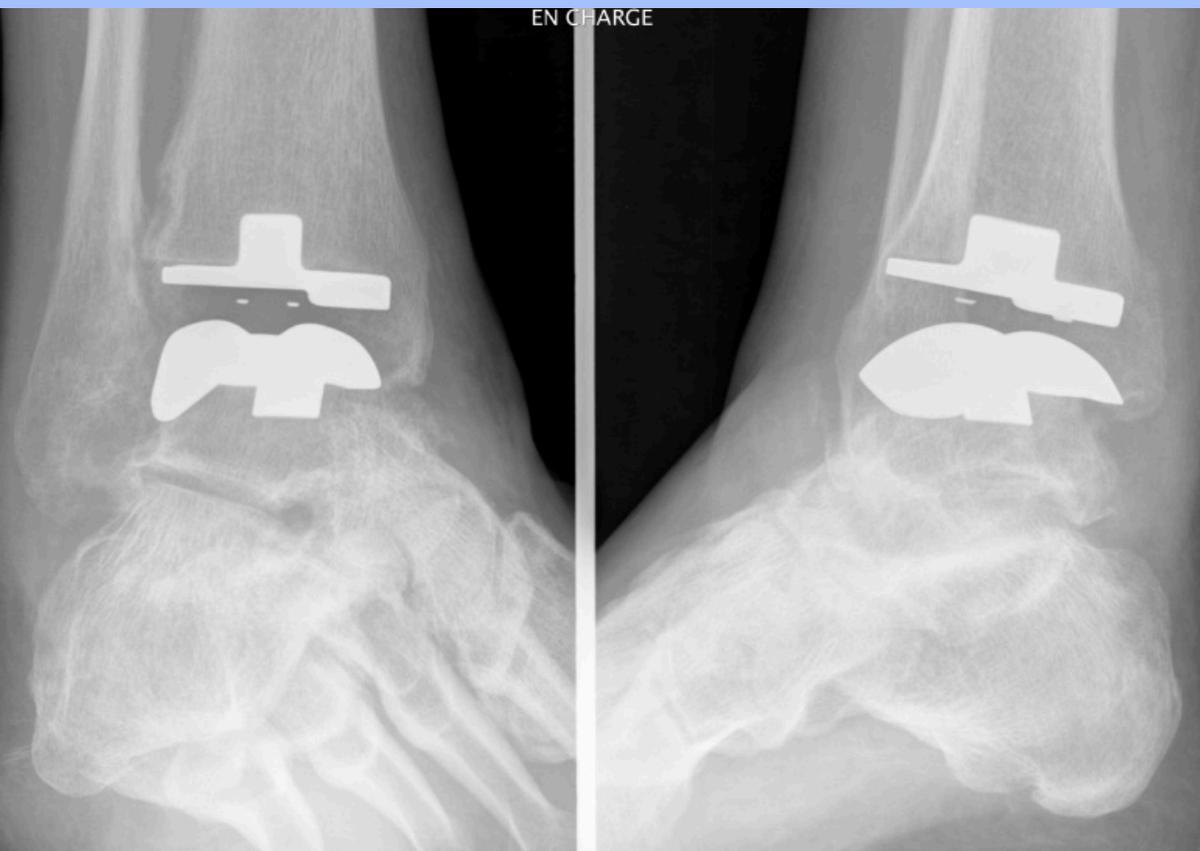

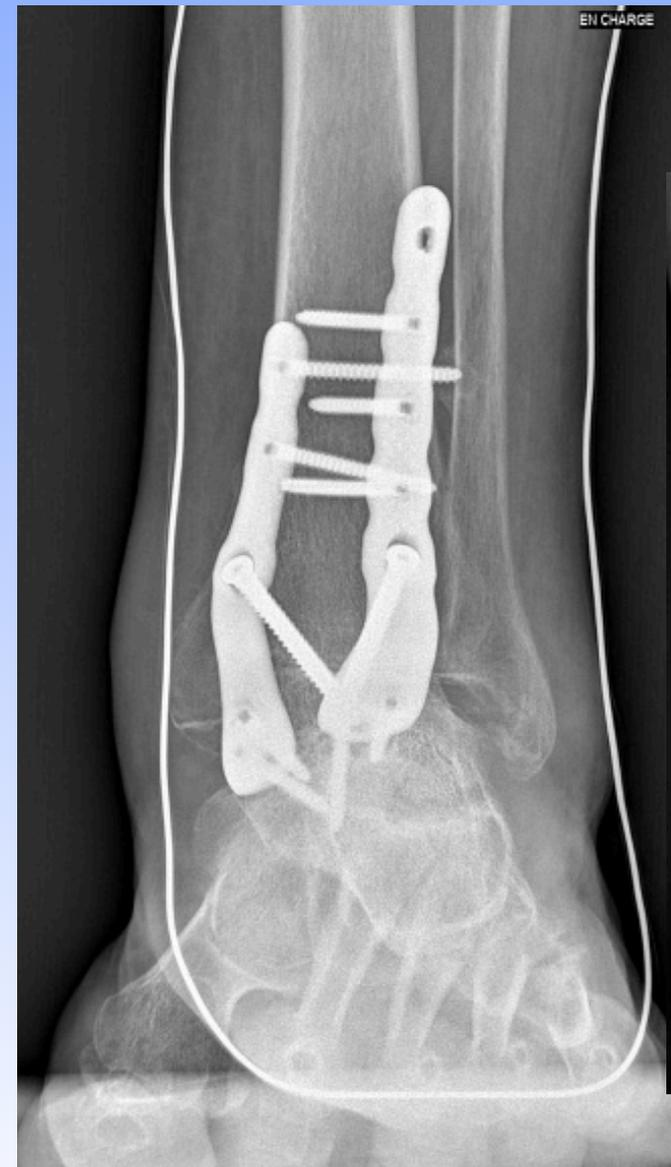

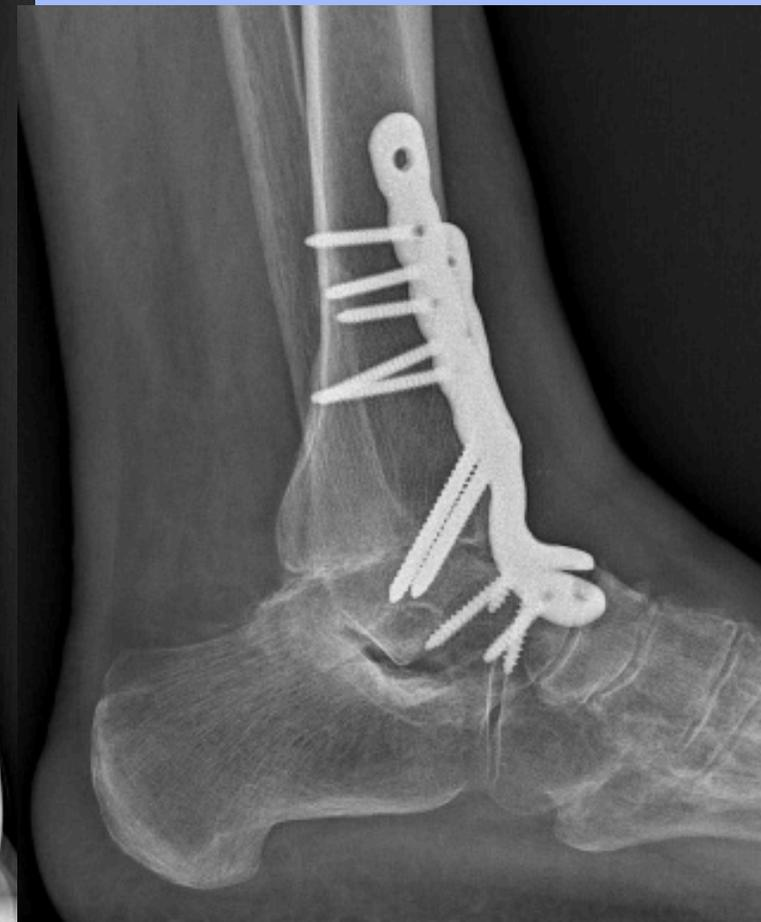

# Rupture d'Achille

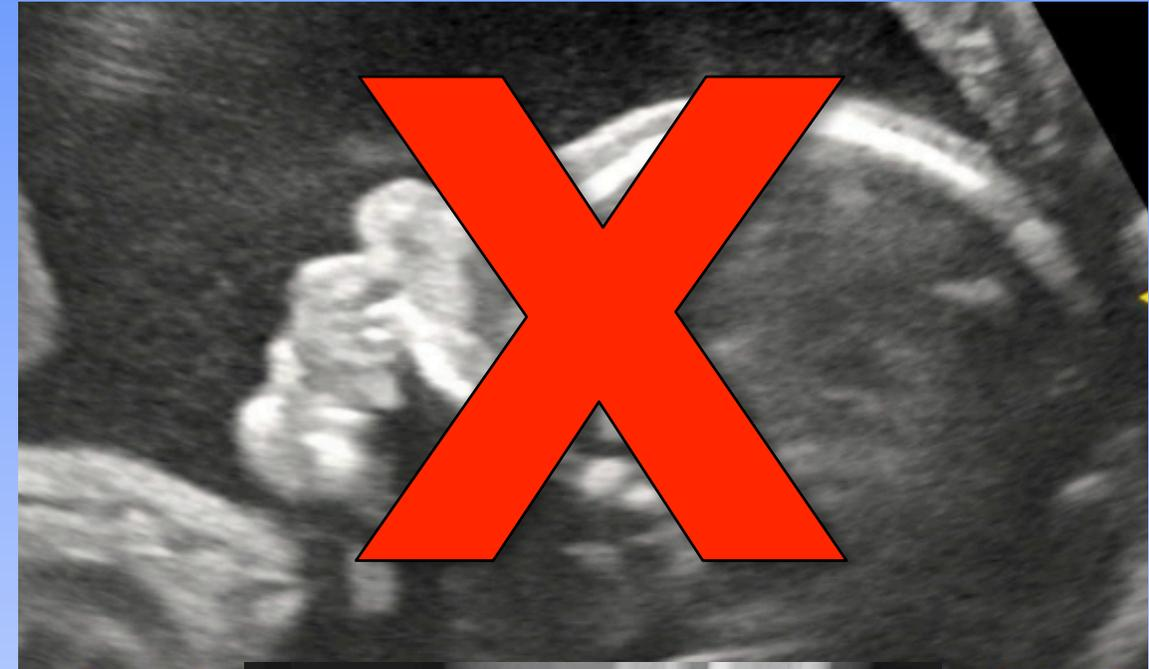

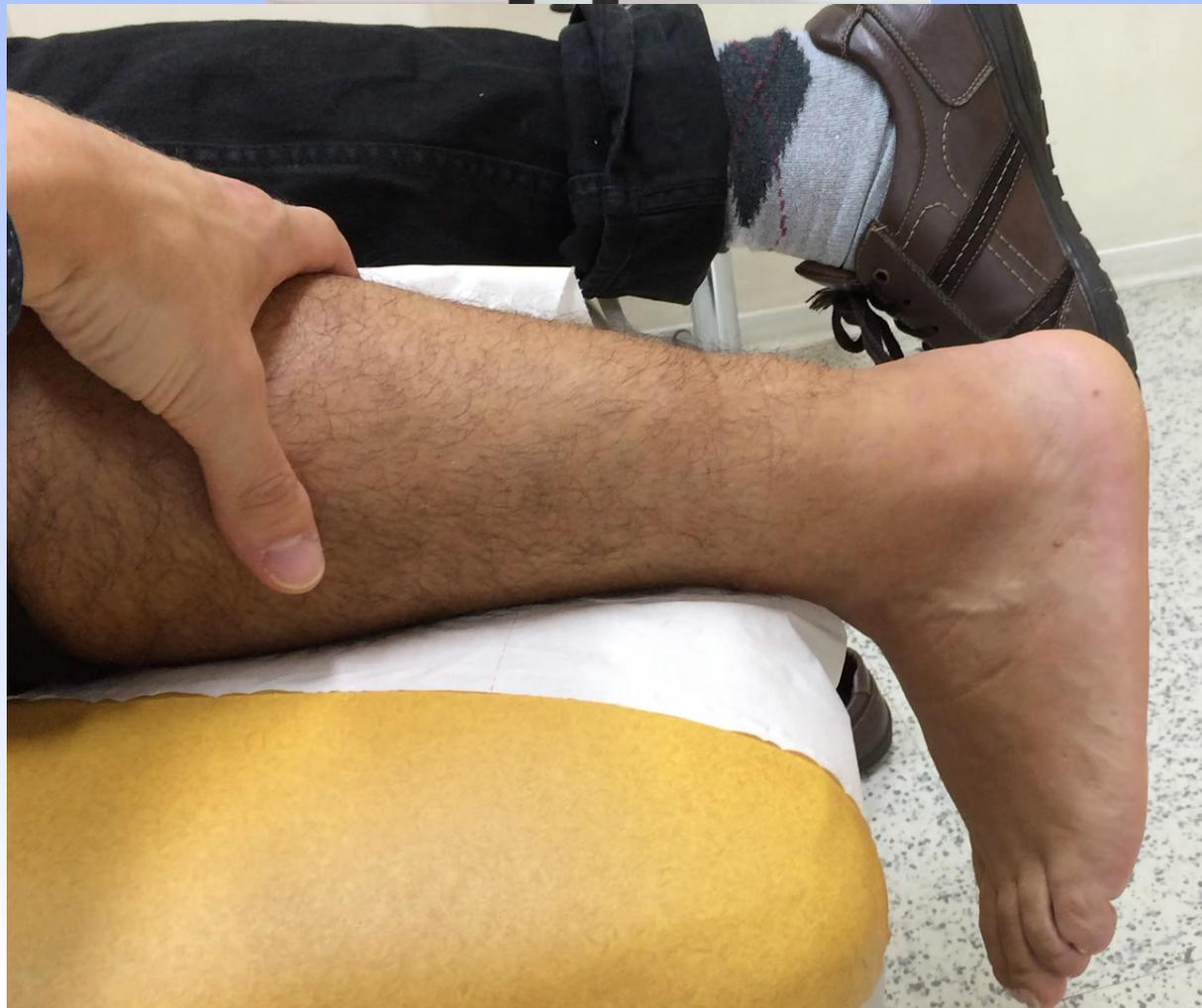

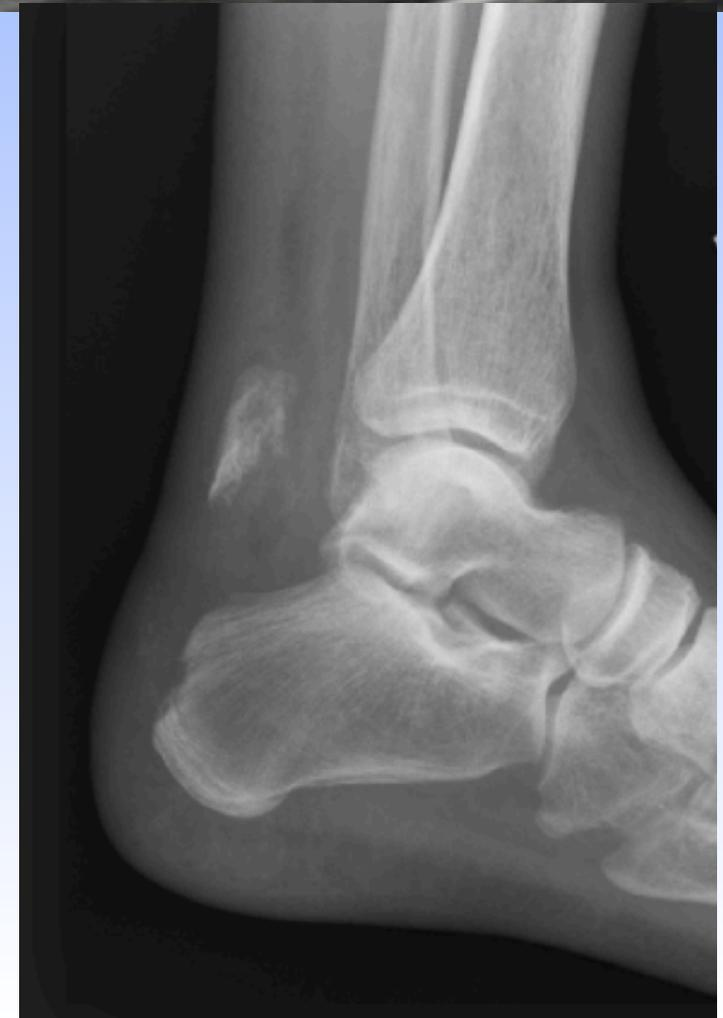

# Arsenal Thérapeutique

Orthopédique - Ciel Ouvert - Percutané



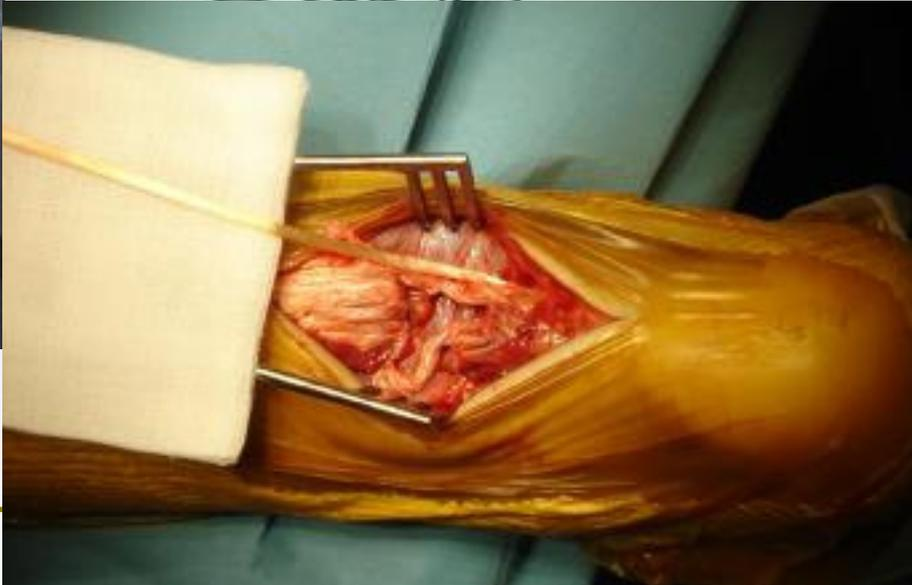

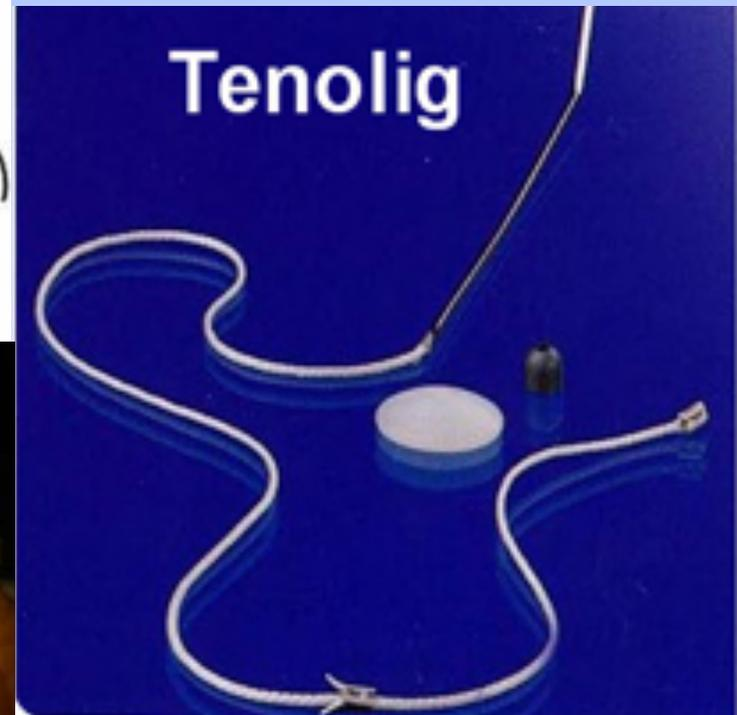

# Tenolig



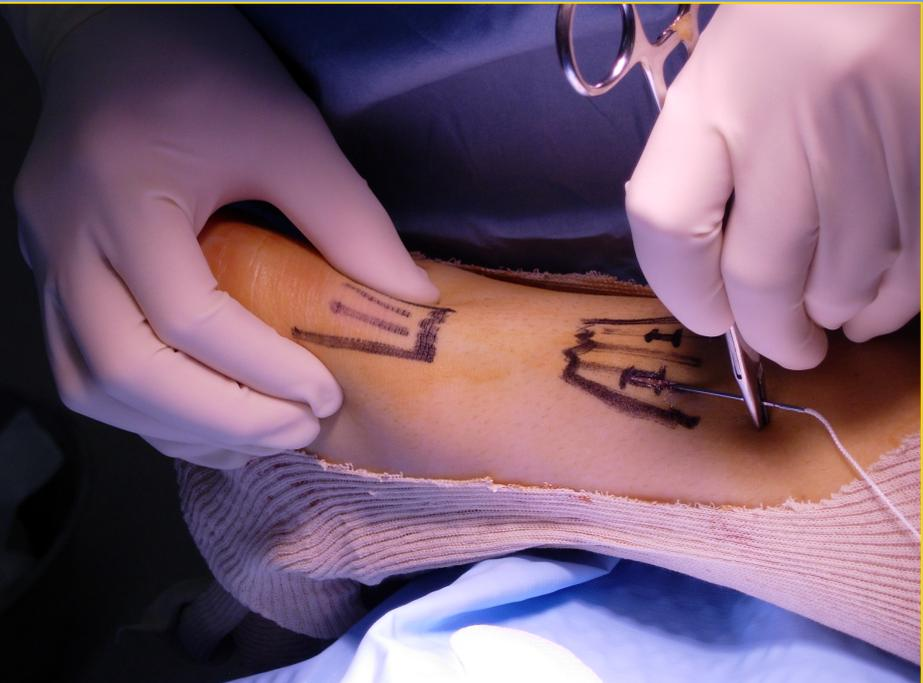

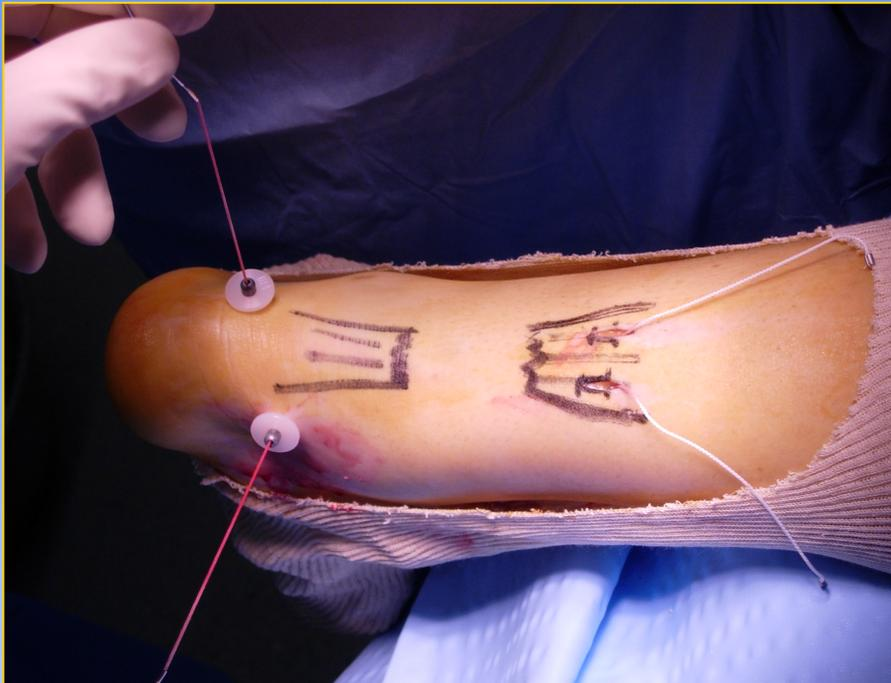

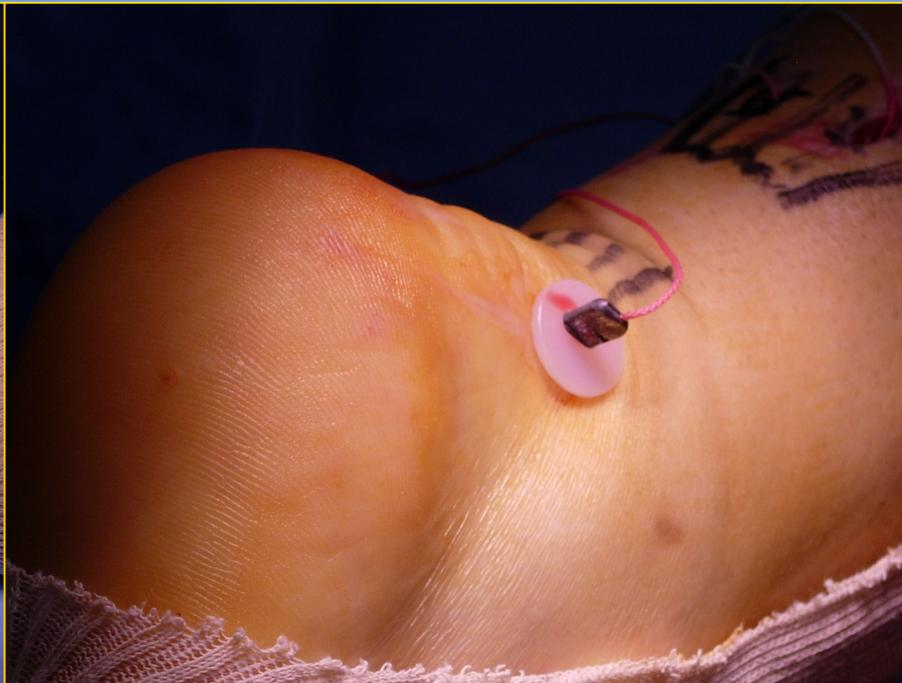

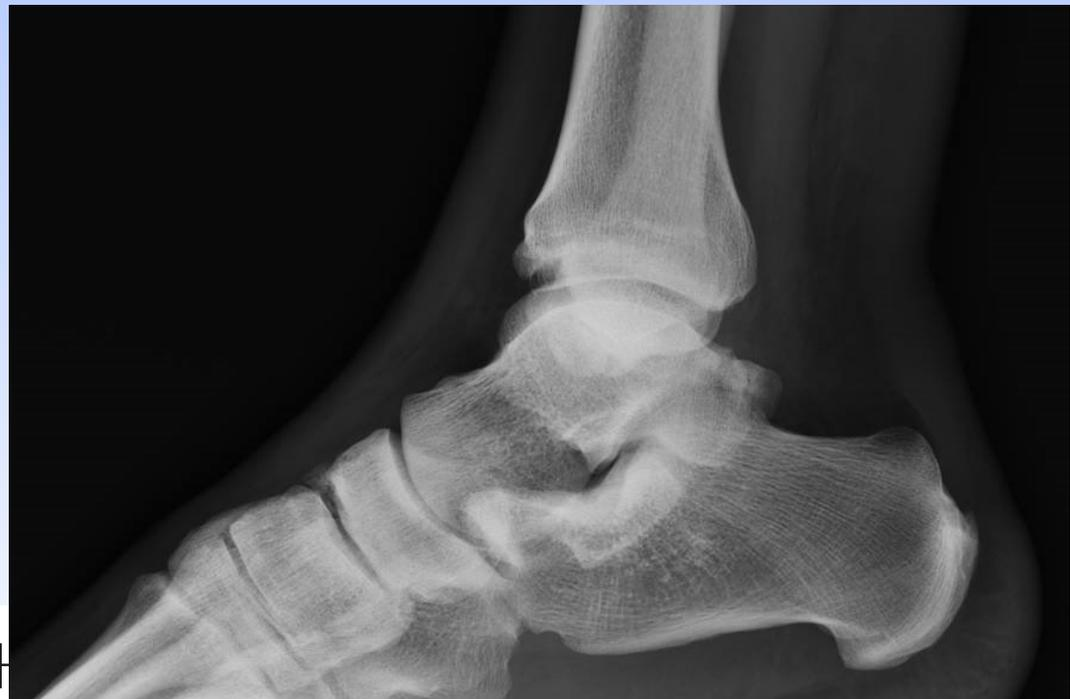

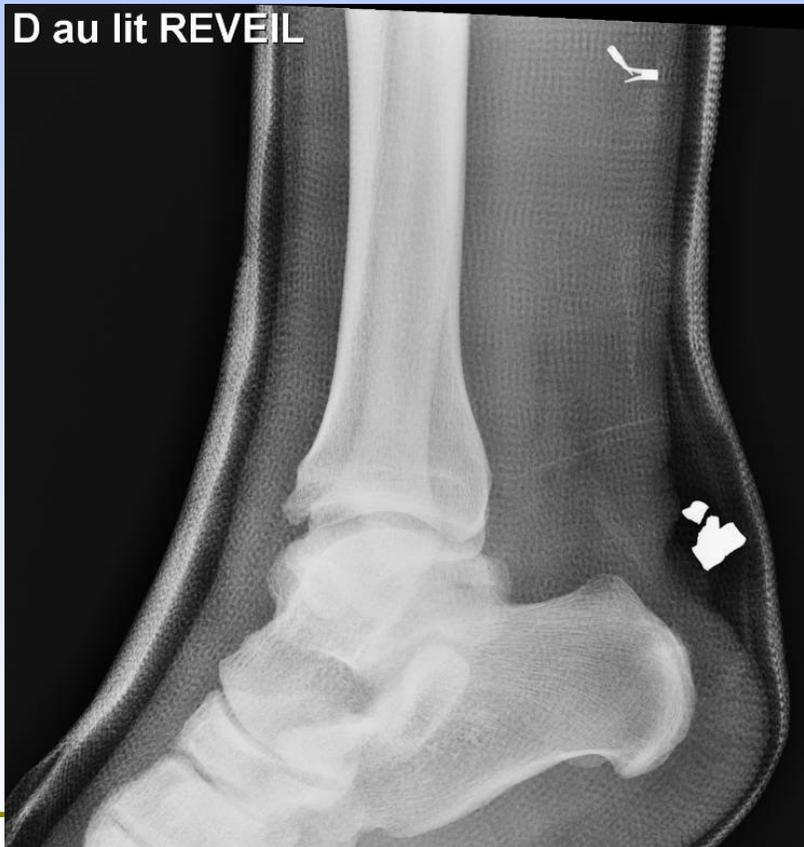

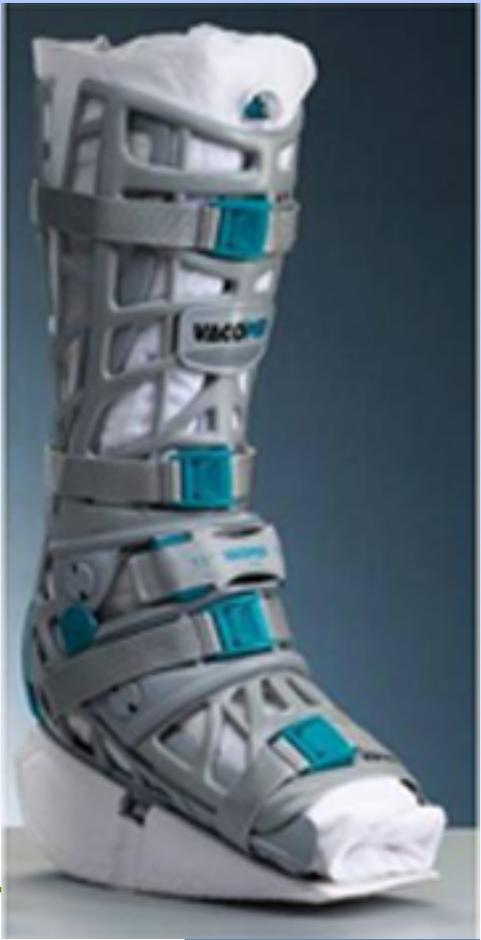

# Tendinopathie



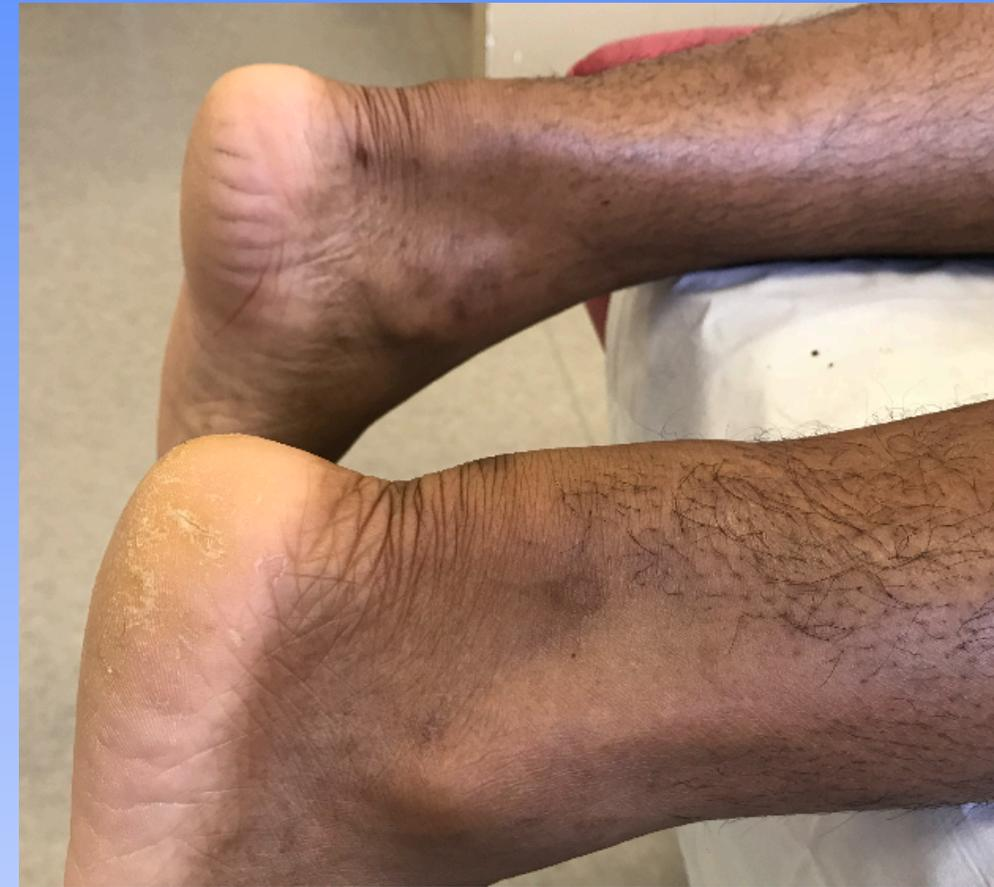

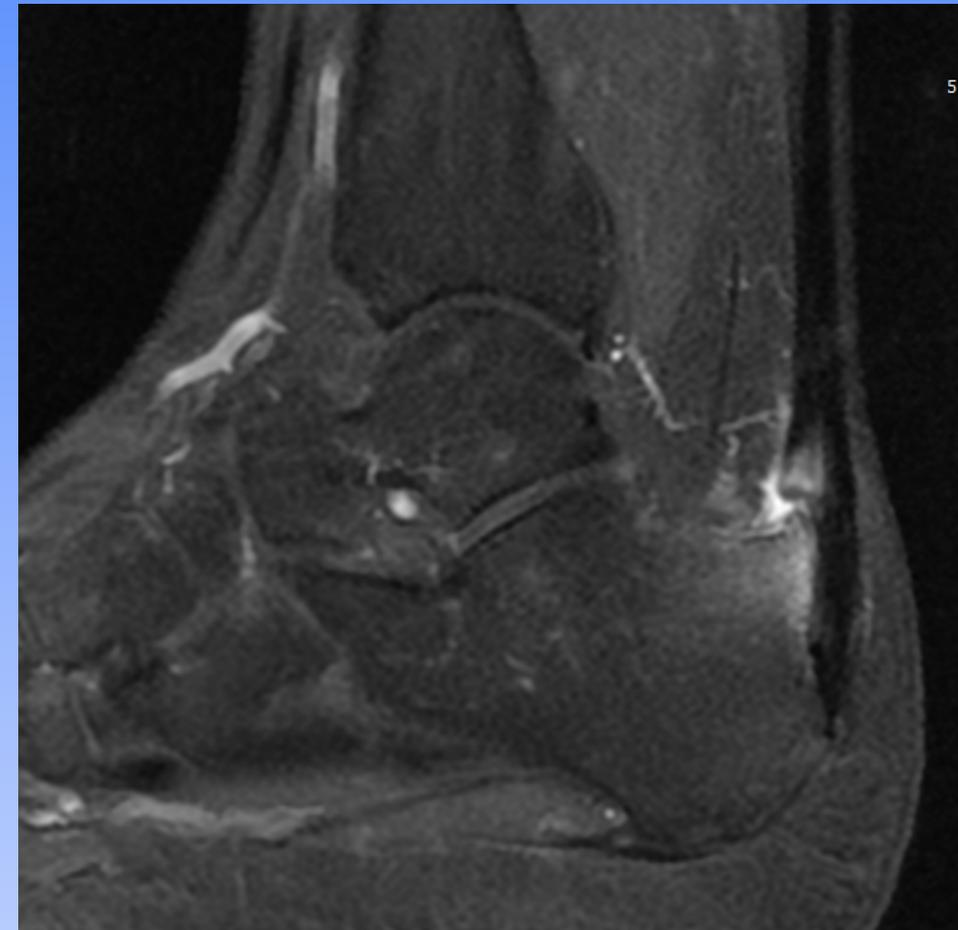

## 1. TTT médical



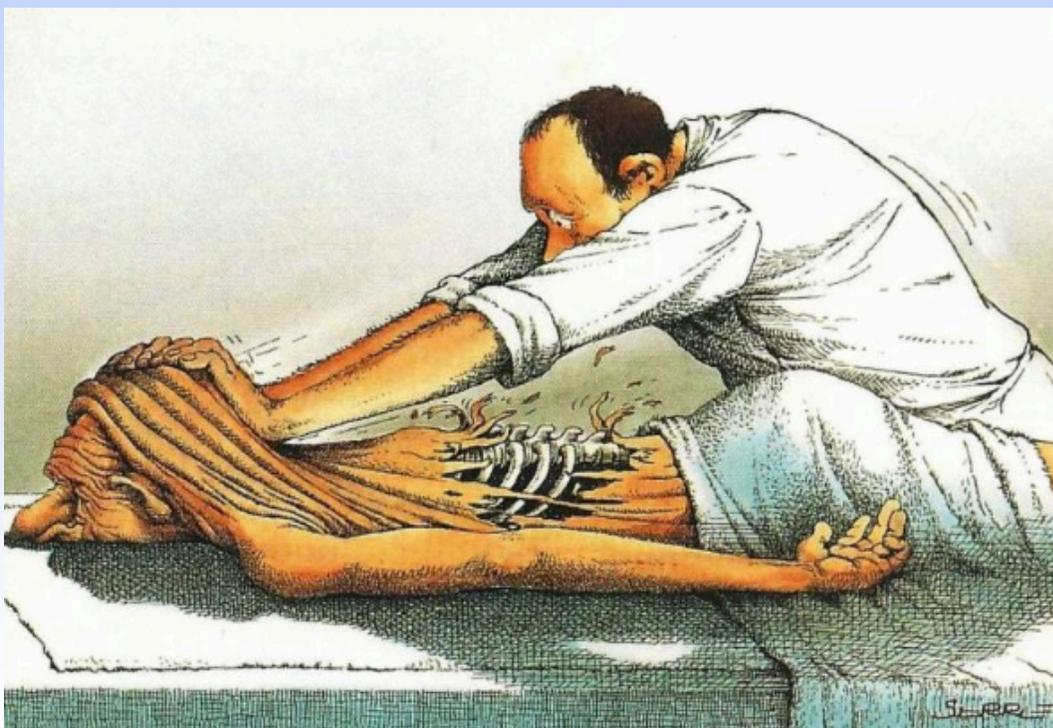

En 2 secondes tout de suite plus grand de 5 à 10 cm !

Le secret...

... est ici !!

Oxyde de choc



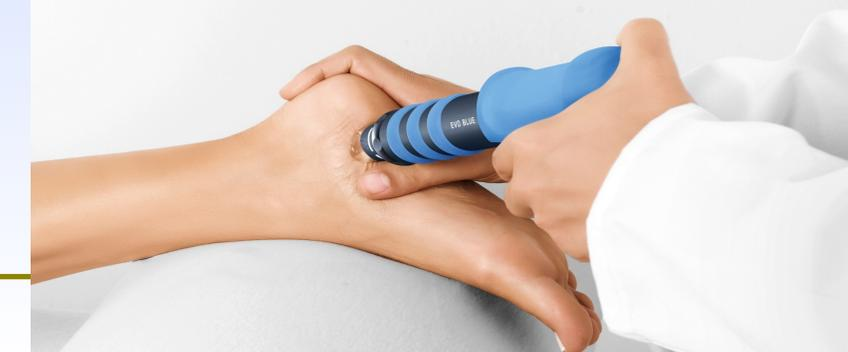

## 2. TTT surgical



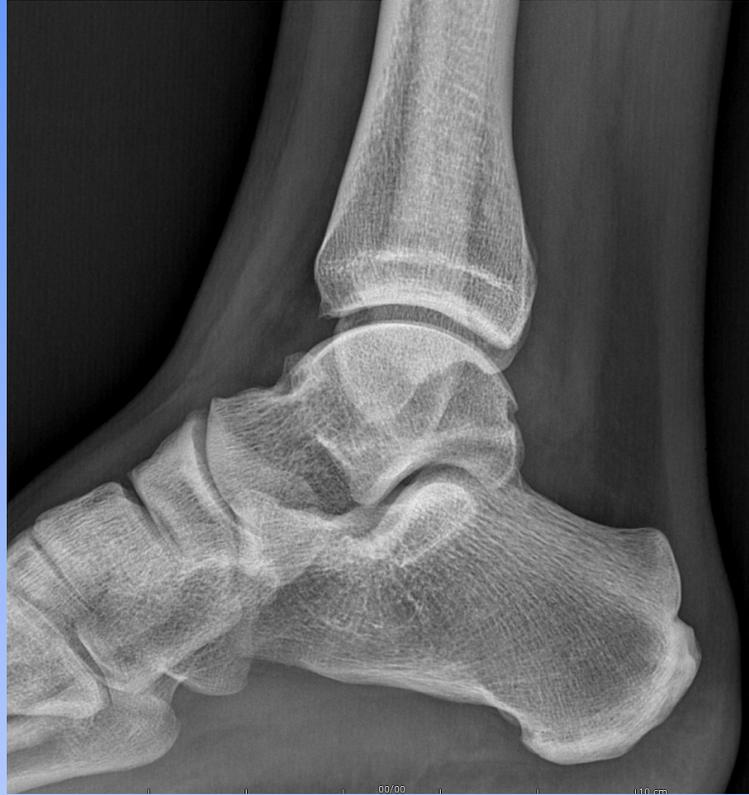

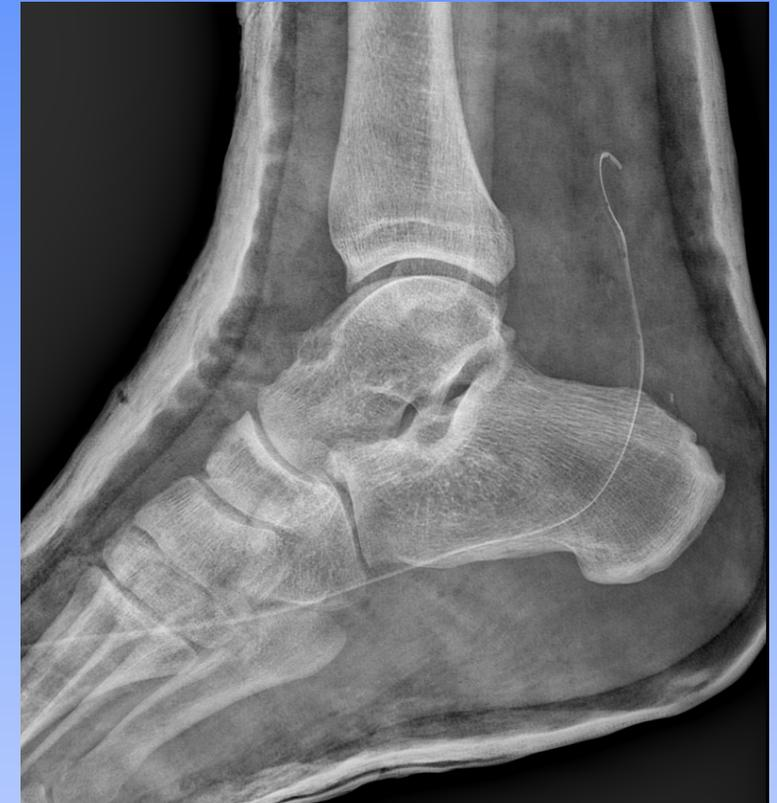

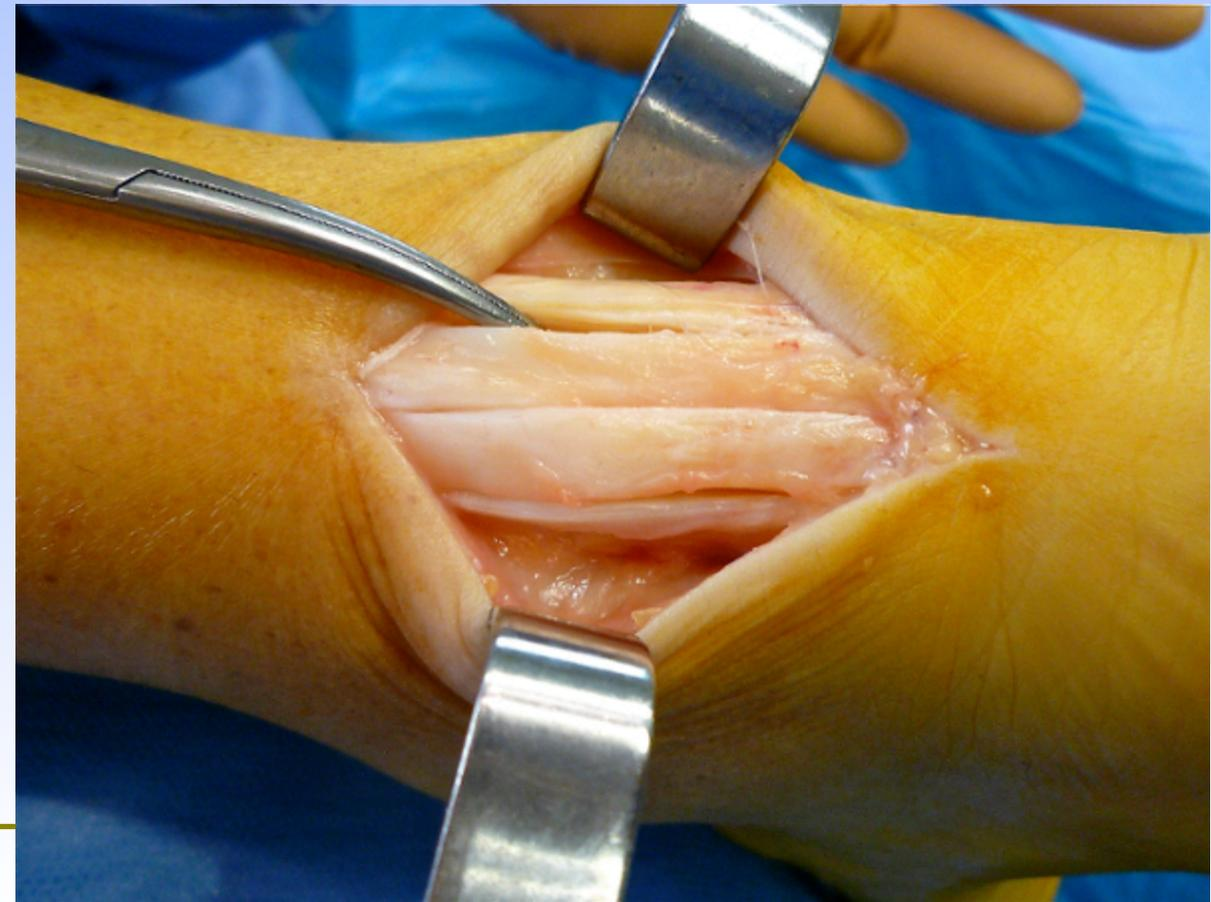

# Luxation des tendons fibulaires

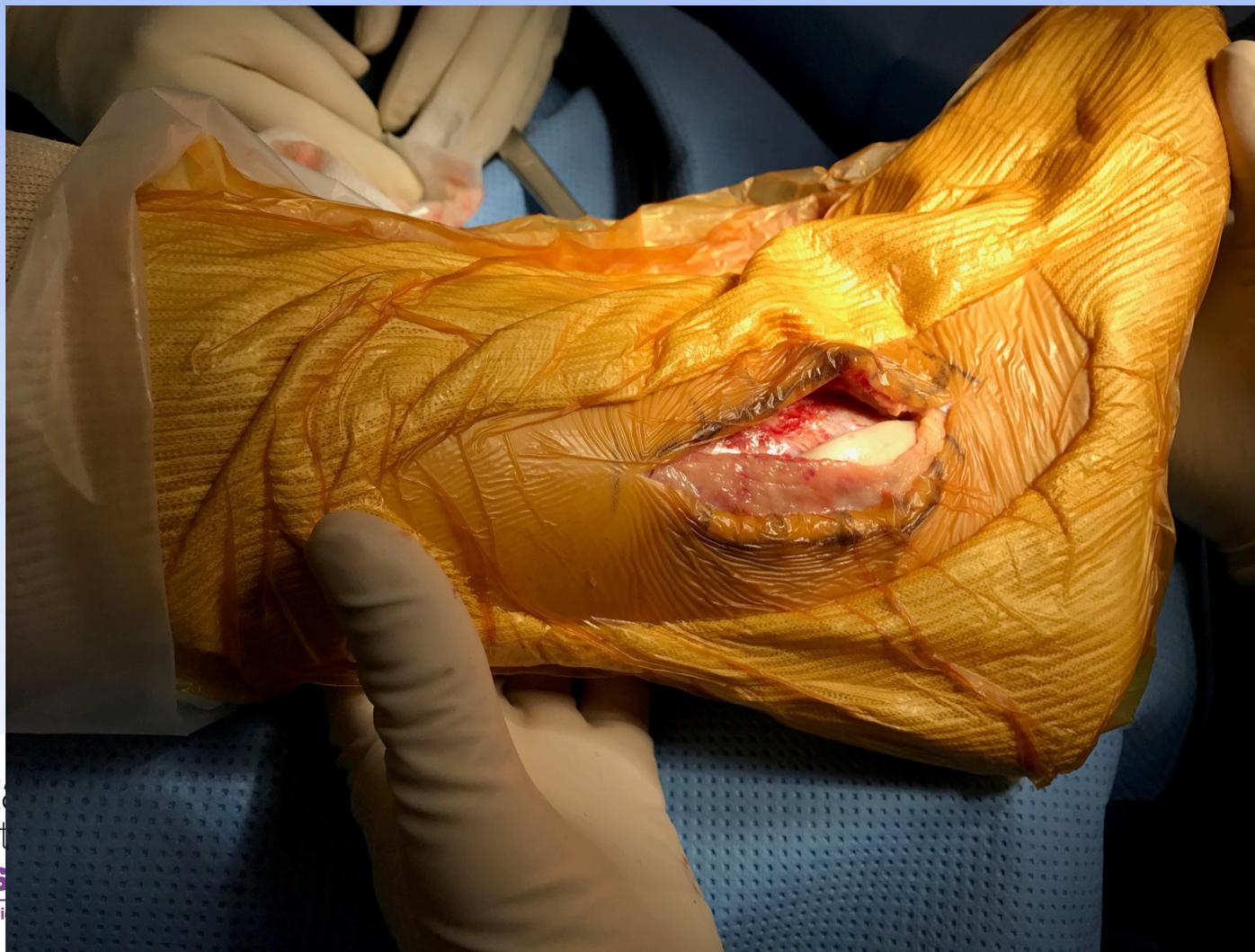

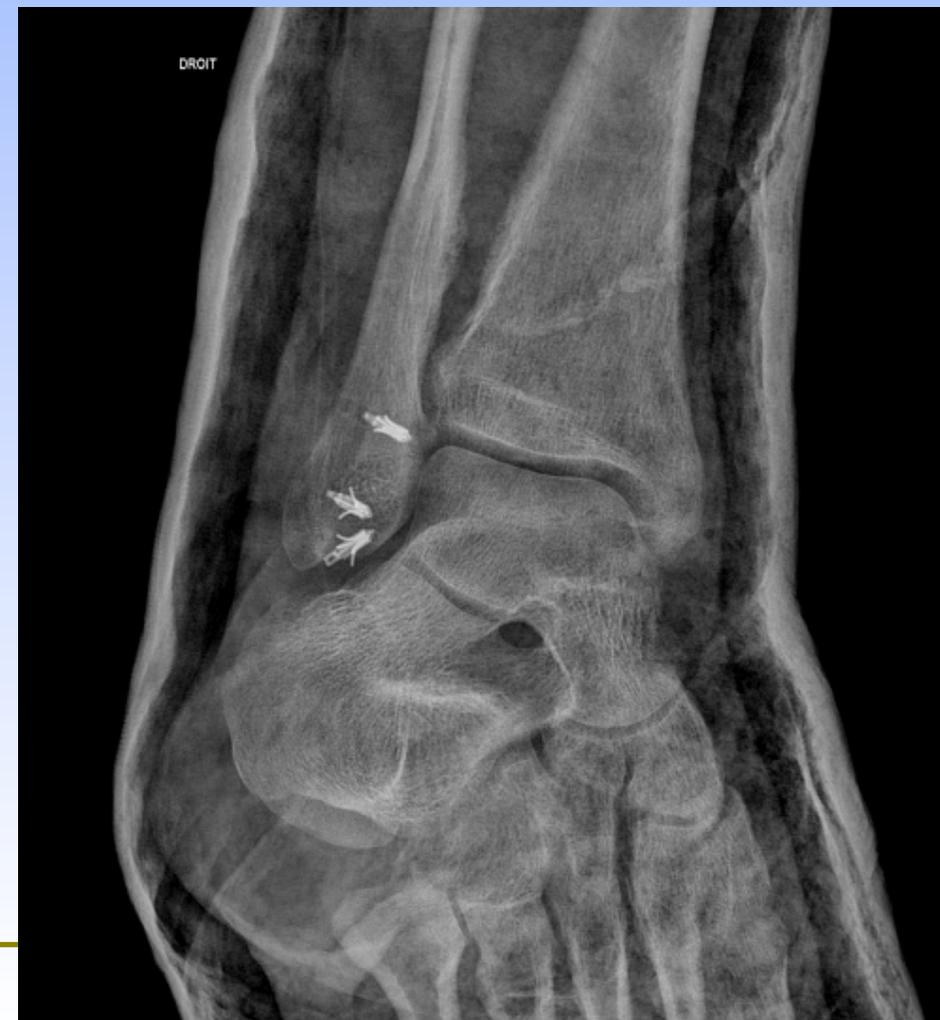

# Synostoses

- H 19 ans, footballeur occasionnel, entorses à répétition depuis l'adolescence, toujours du même côté
- Testing : articulation sous-talienne enraidie unilatérale



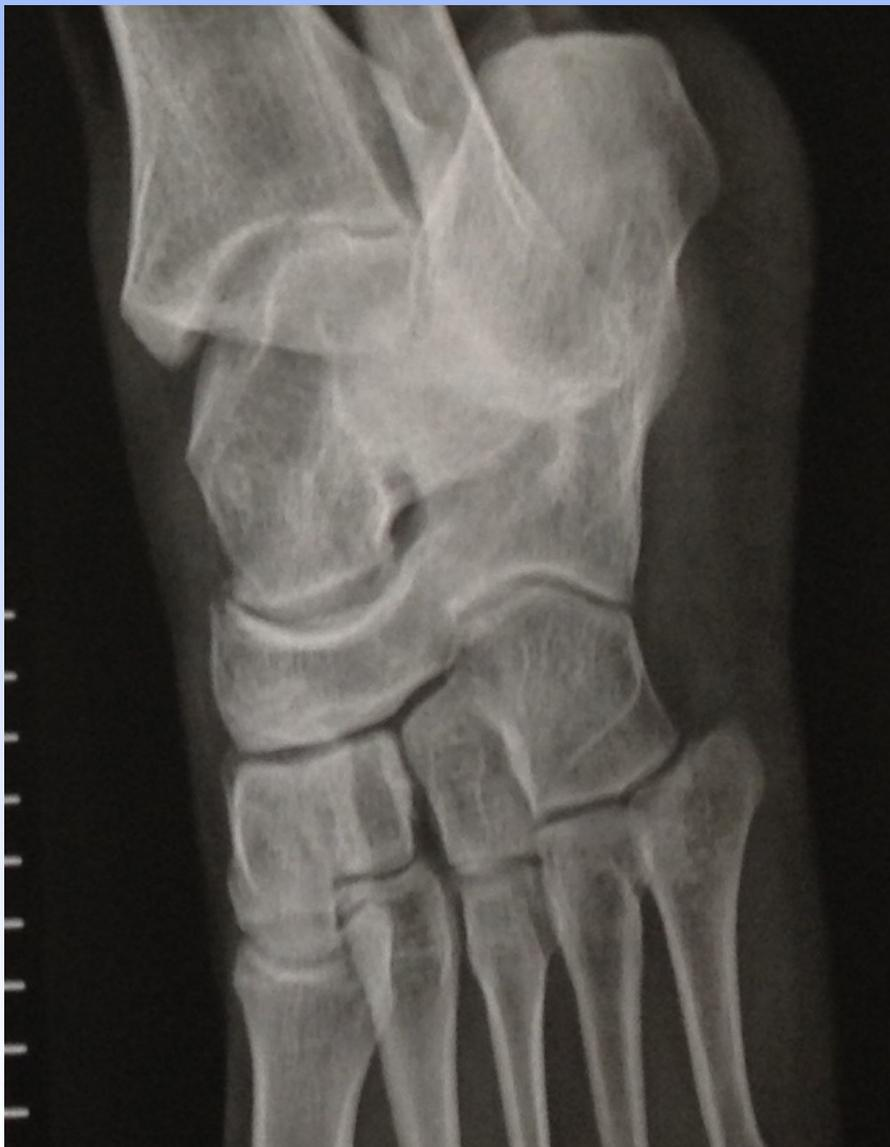

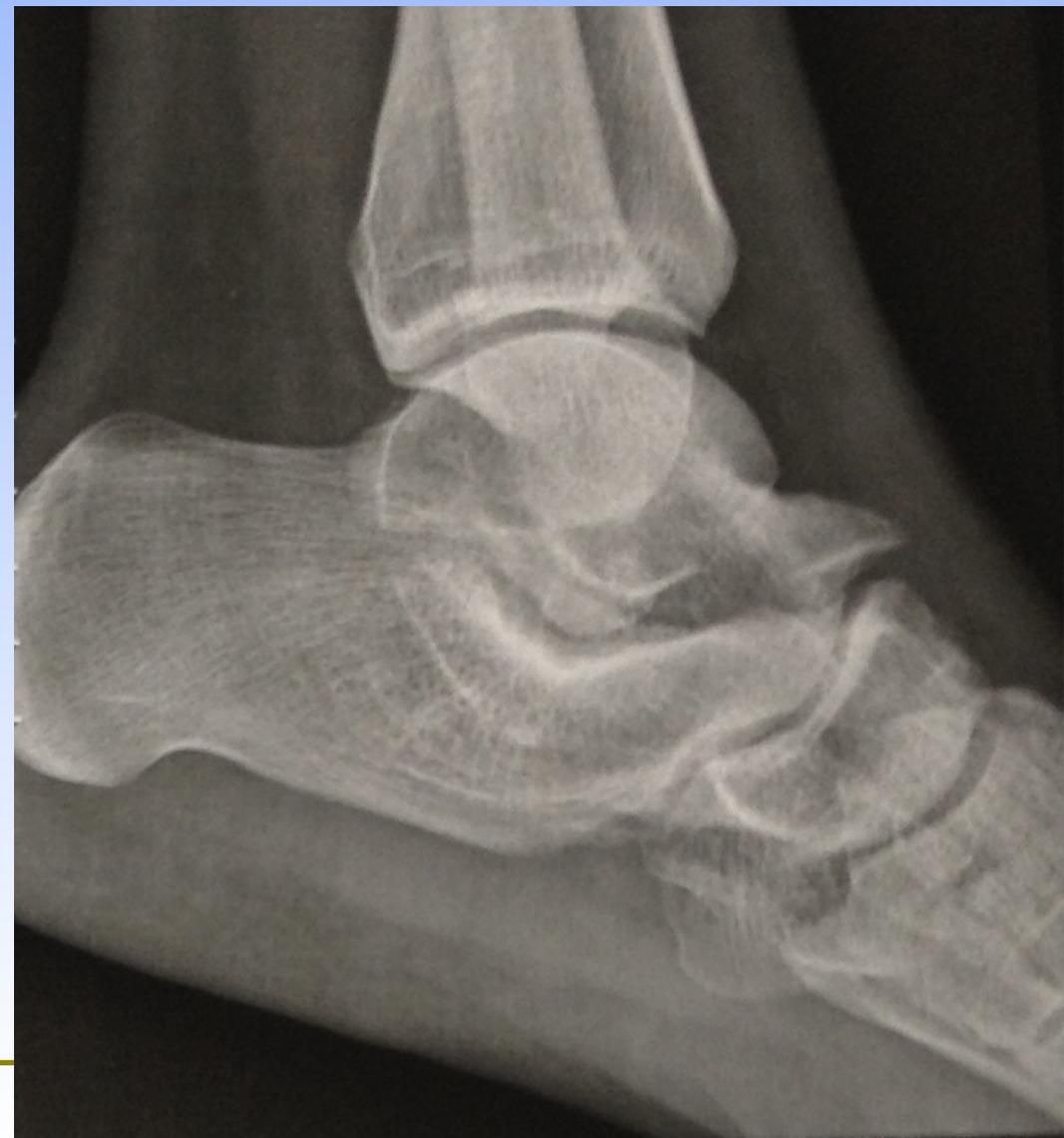

# Synostoses



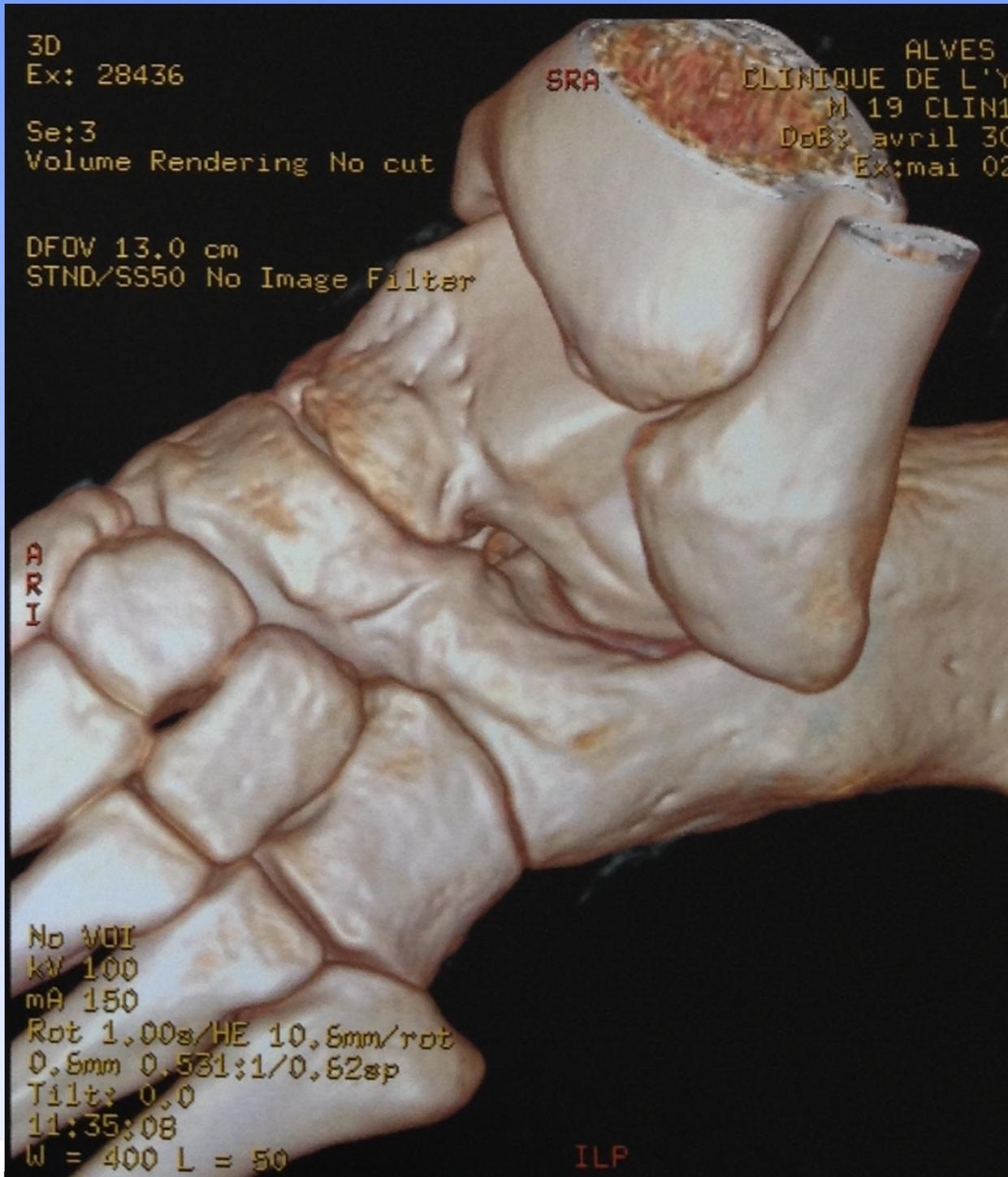

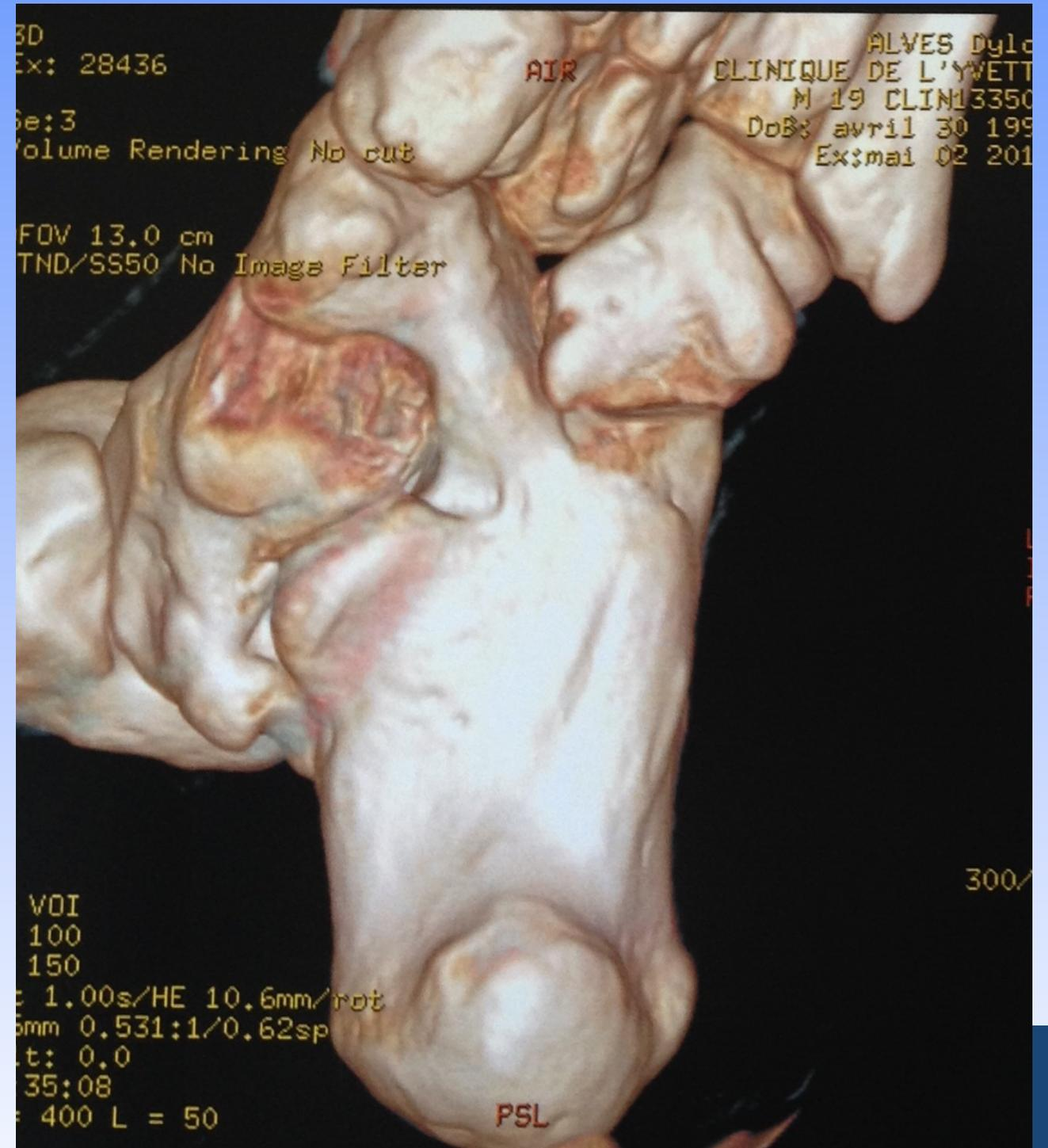

# MERCI POUR VOTRE ATTENTION

